Prezentacija za dopler na krvni sadovi

Edukacija obavena vo K.C. VOJVODINE –Novi Sad

dr.spec .Snezana Matovic

dr.spec.Nadir Ajruli



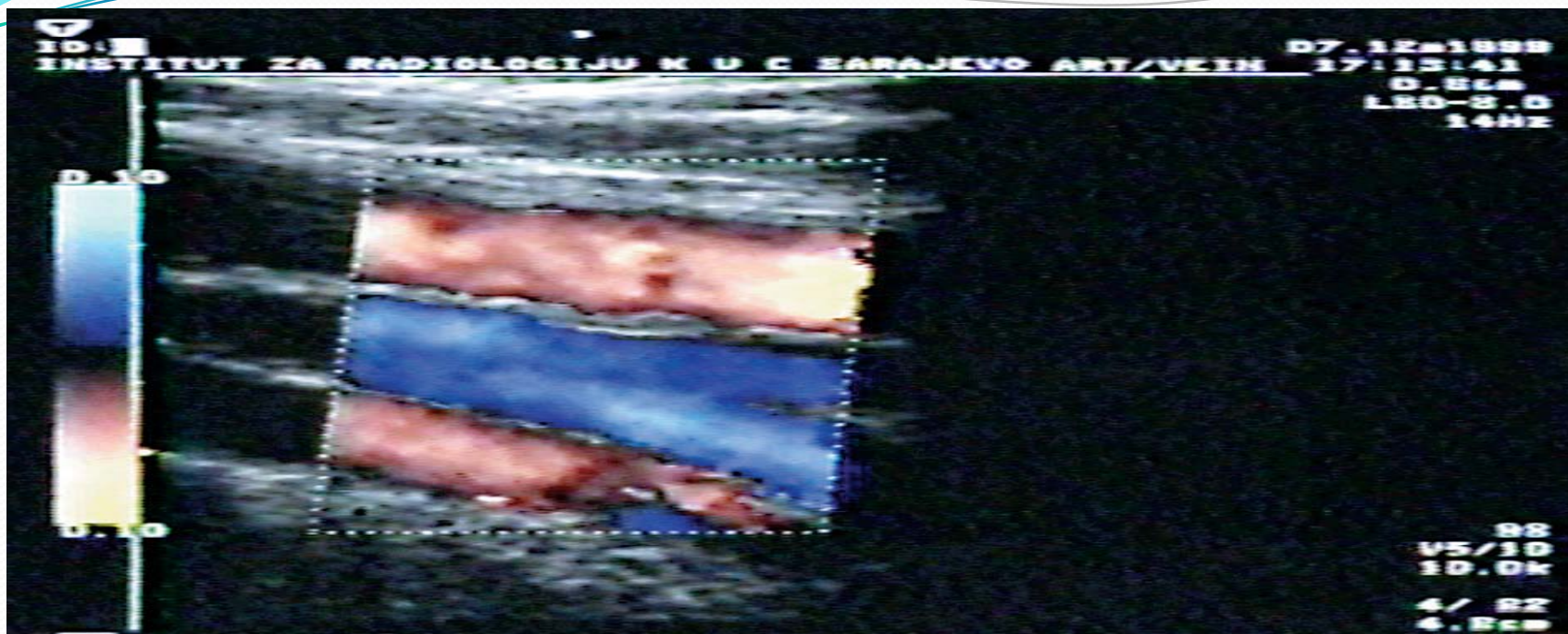

- Sematski prikaz normalnog volumena krvni sadova



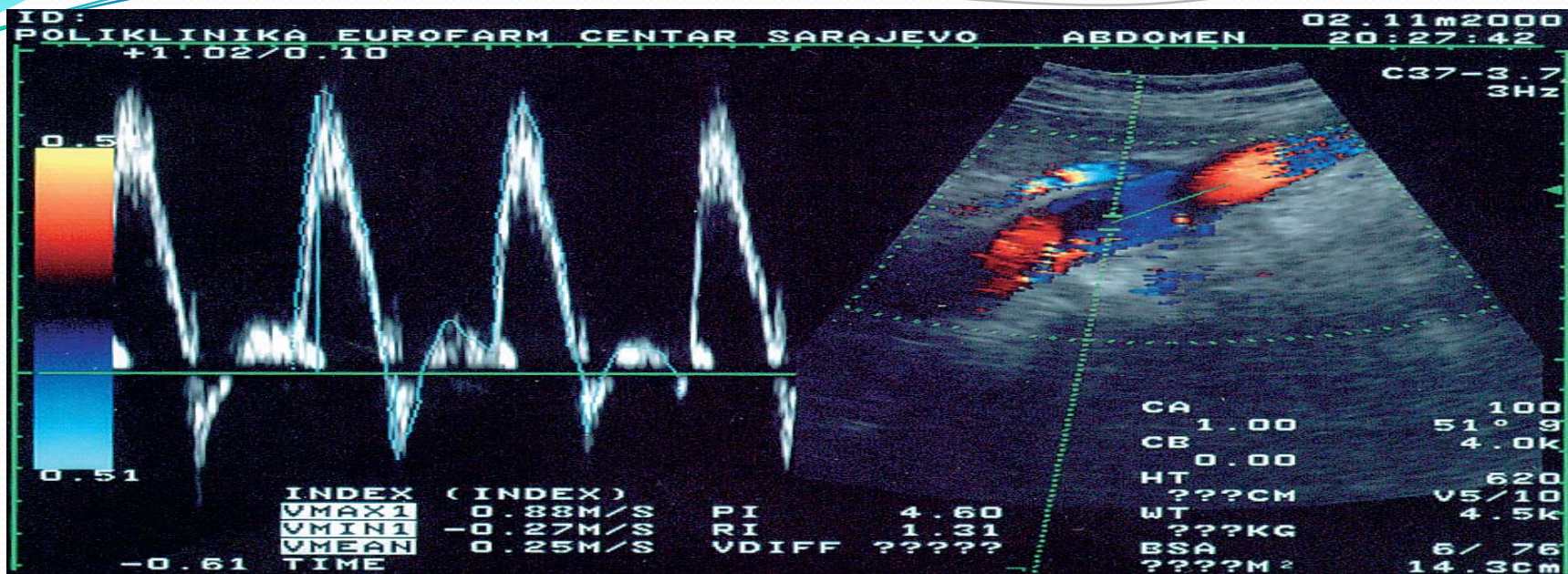

- Sematski prikaz normalnog trifazicnog tipa spektra kaj A.A



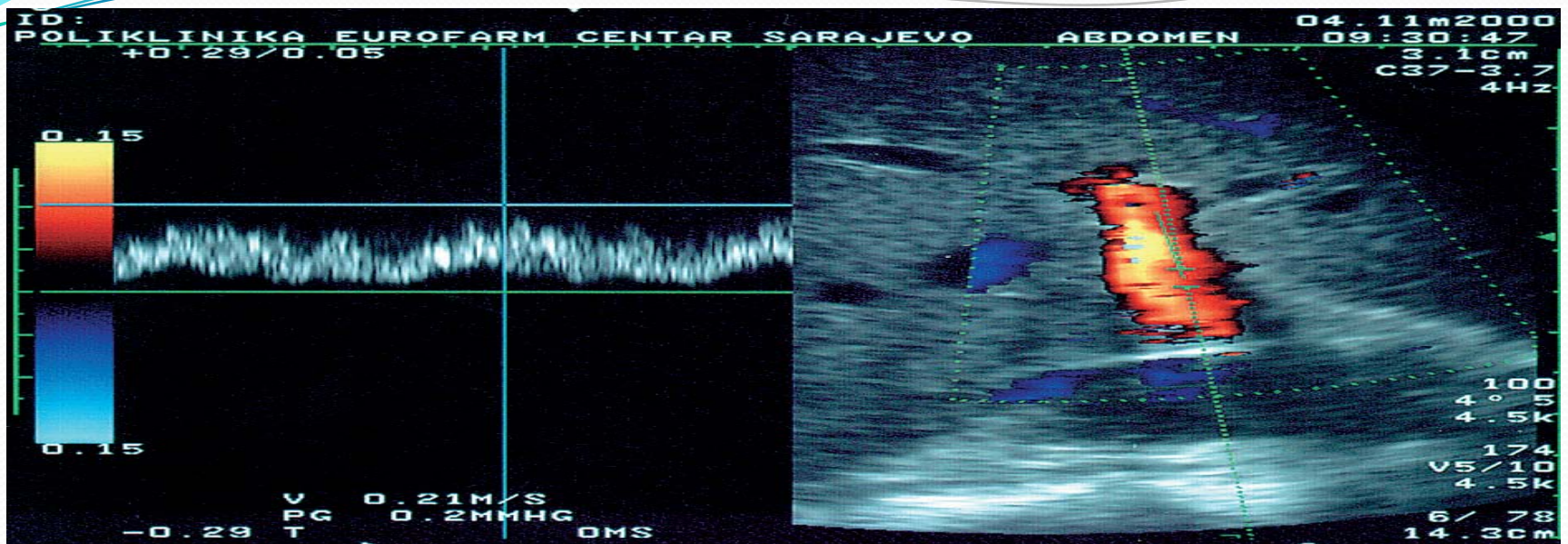

- Sematski prokaz vena so sreden kalibar



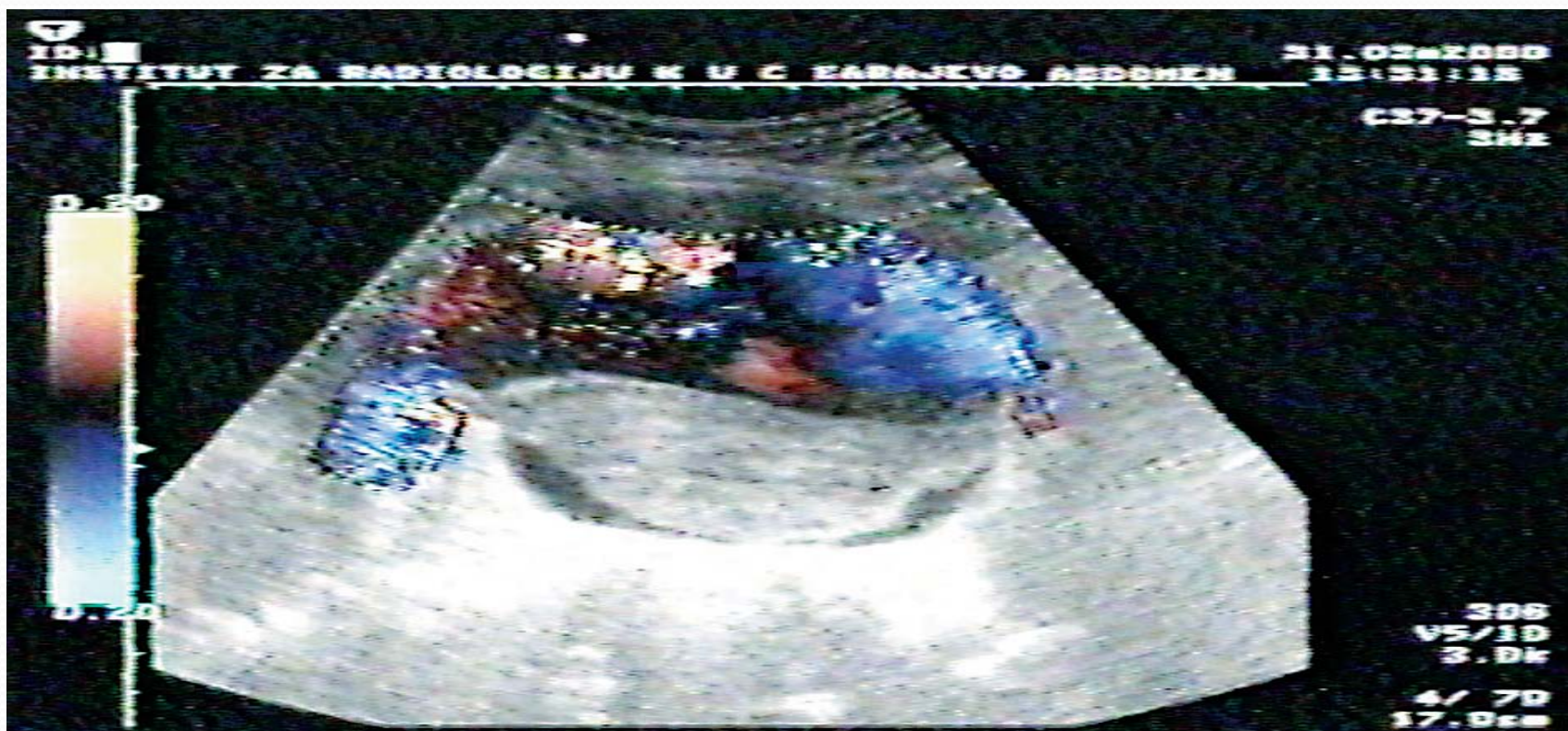

- Sematski prikaz turbulentog protoka kaj dilatiran krven sad.



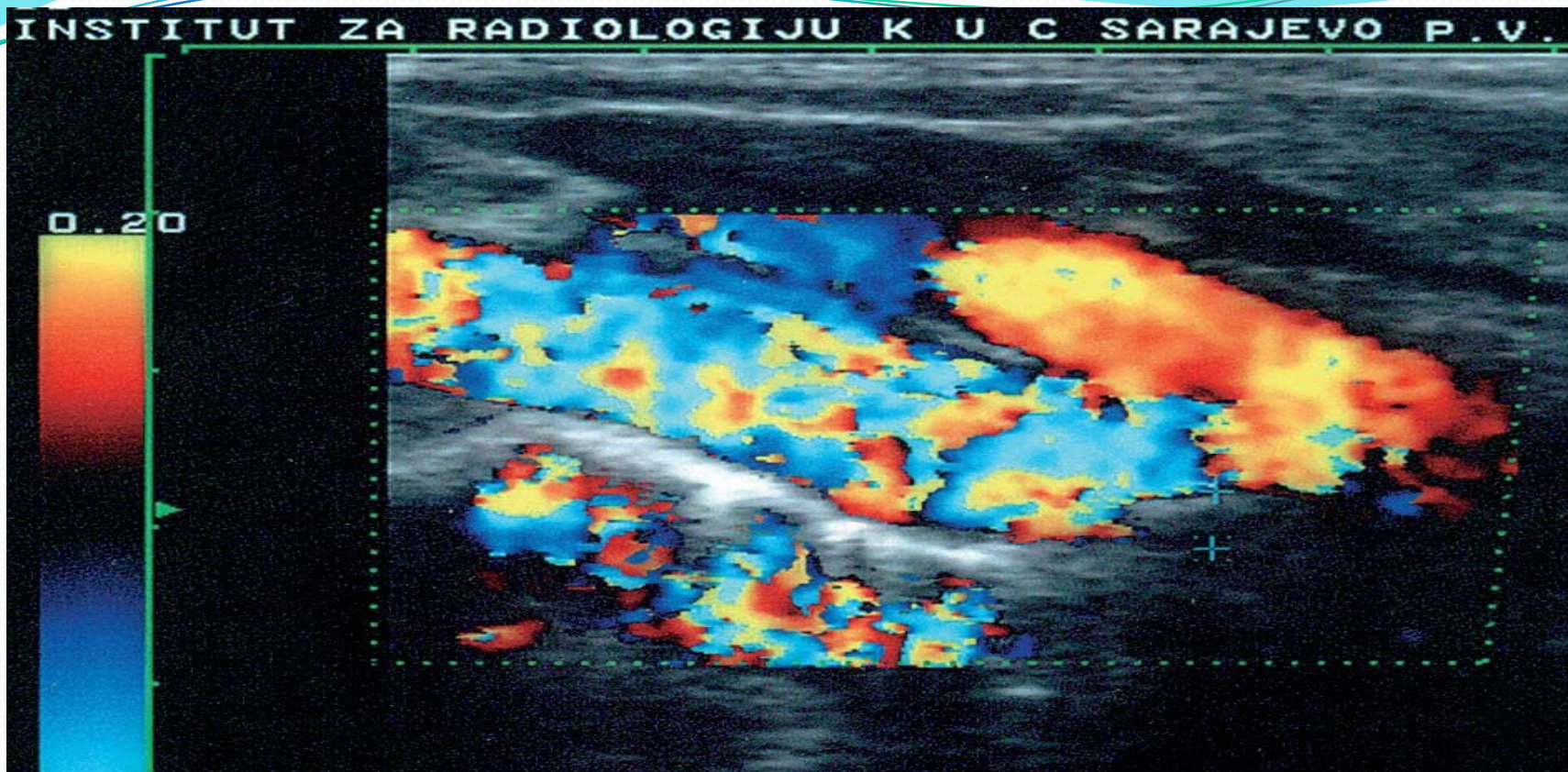

- Sematski prikaz kaj insuficientio bulbus aorte



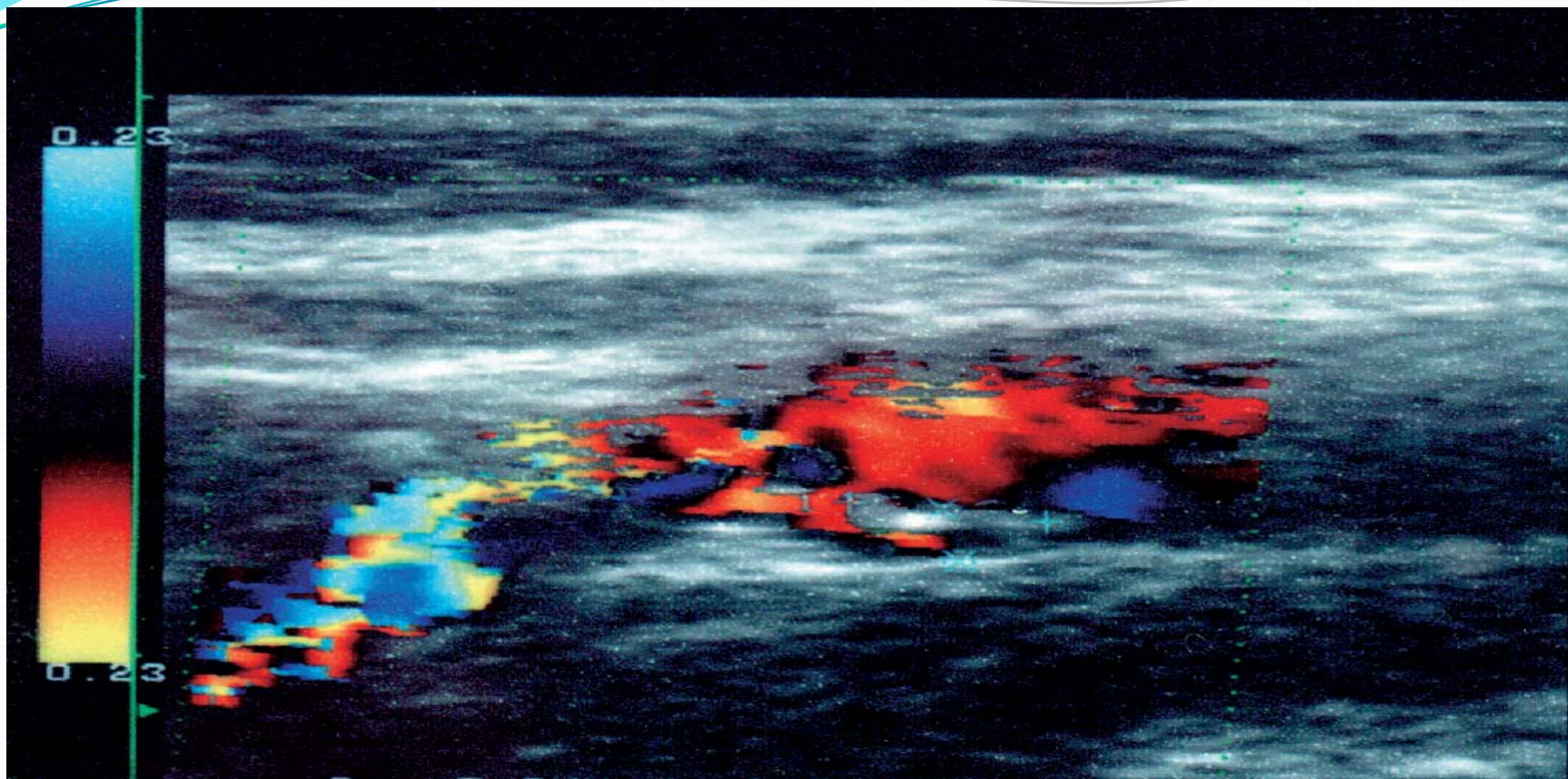

- Sematski prikaz kaj stenoza na aorta abdominalis



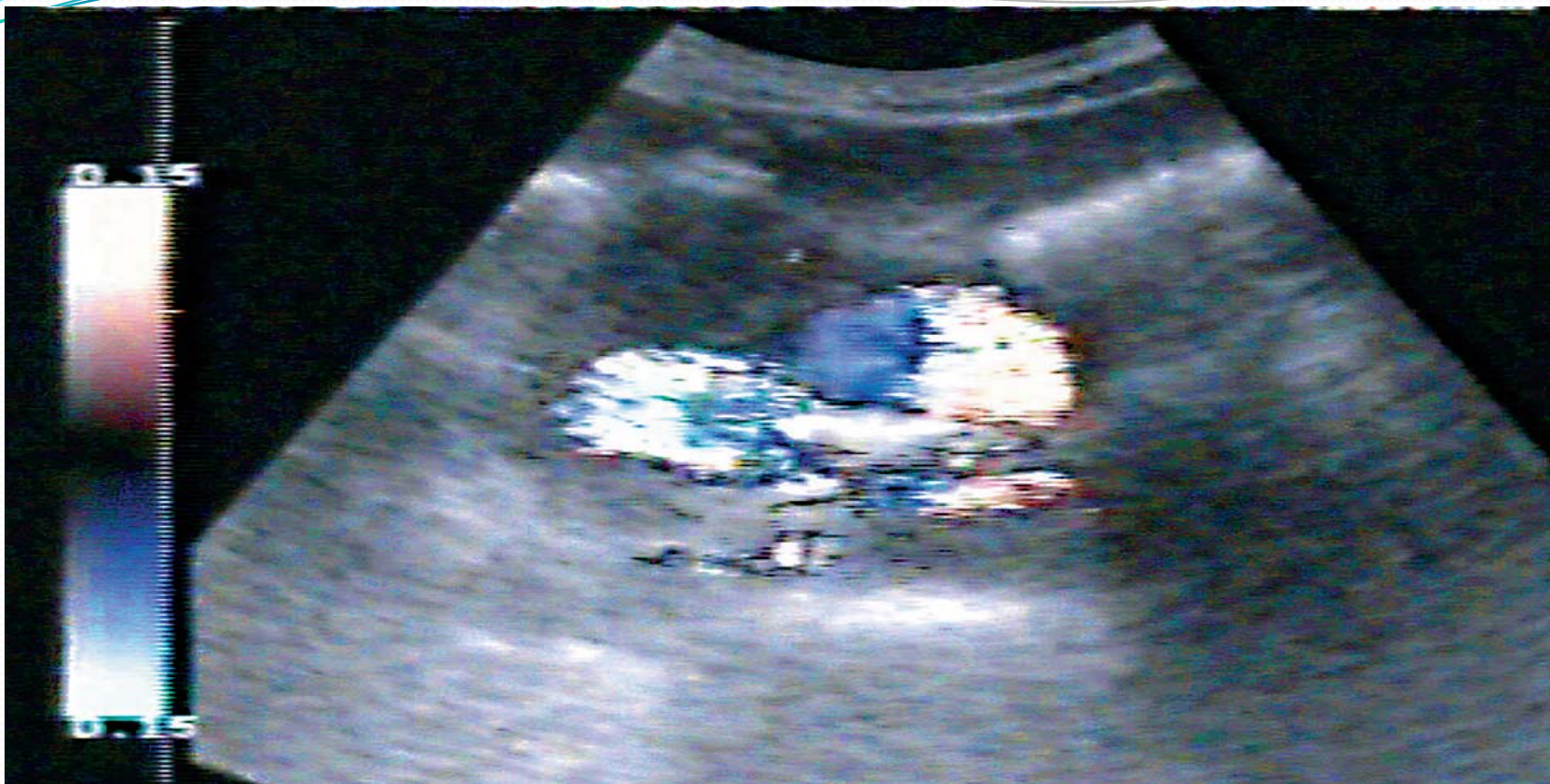

- Sematski prikaz aneurizma aorte abdominalis



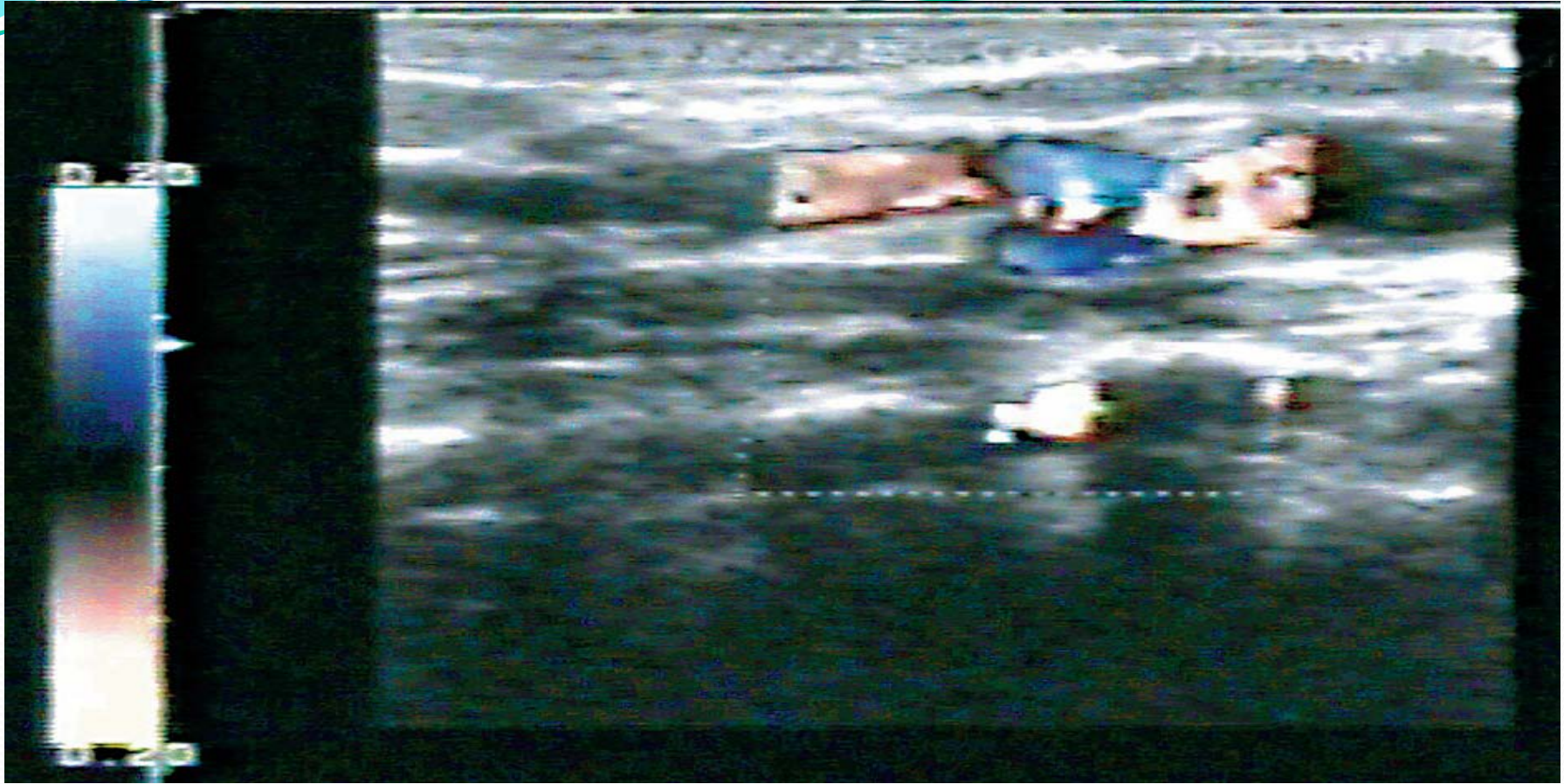

- Sematski prikaz ulceroznog plaka



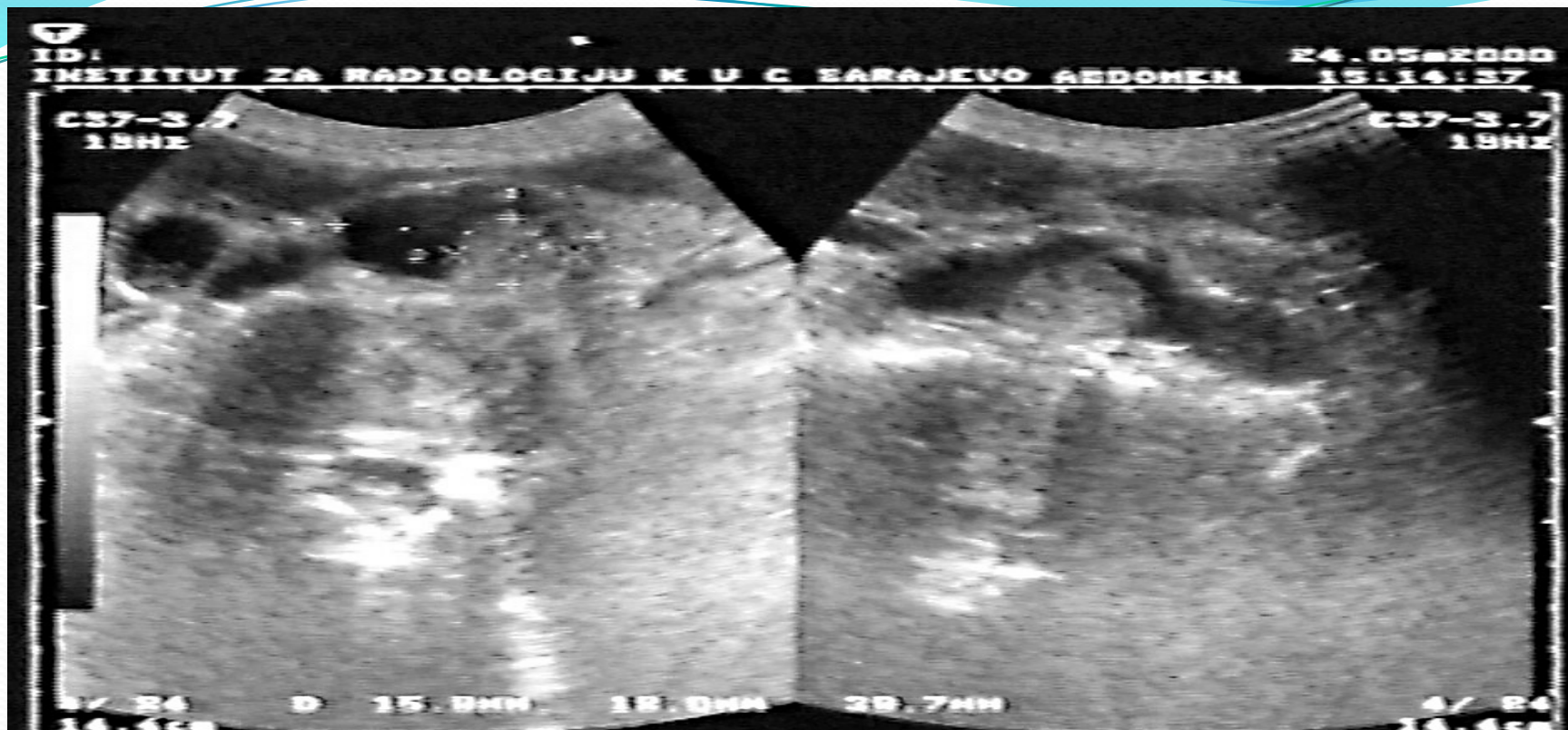

- Sematski prikaz tromboze AA



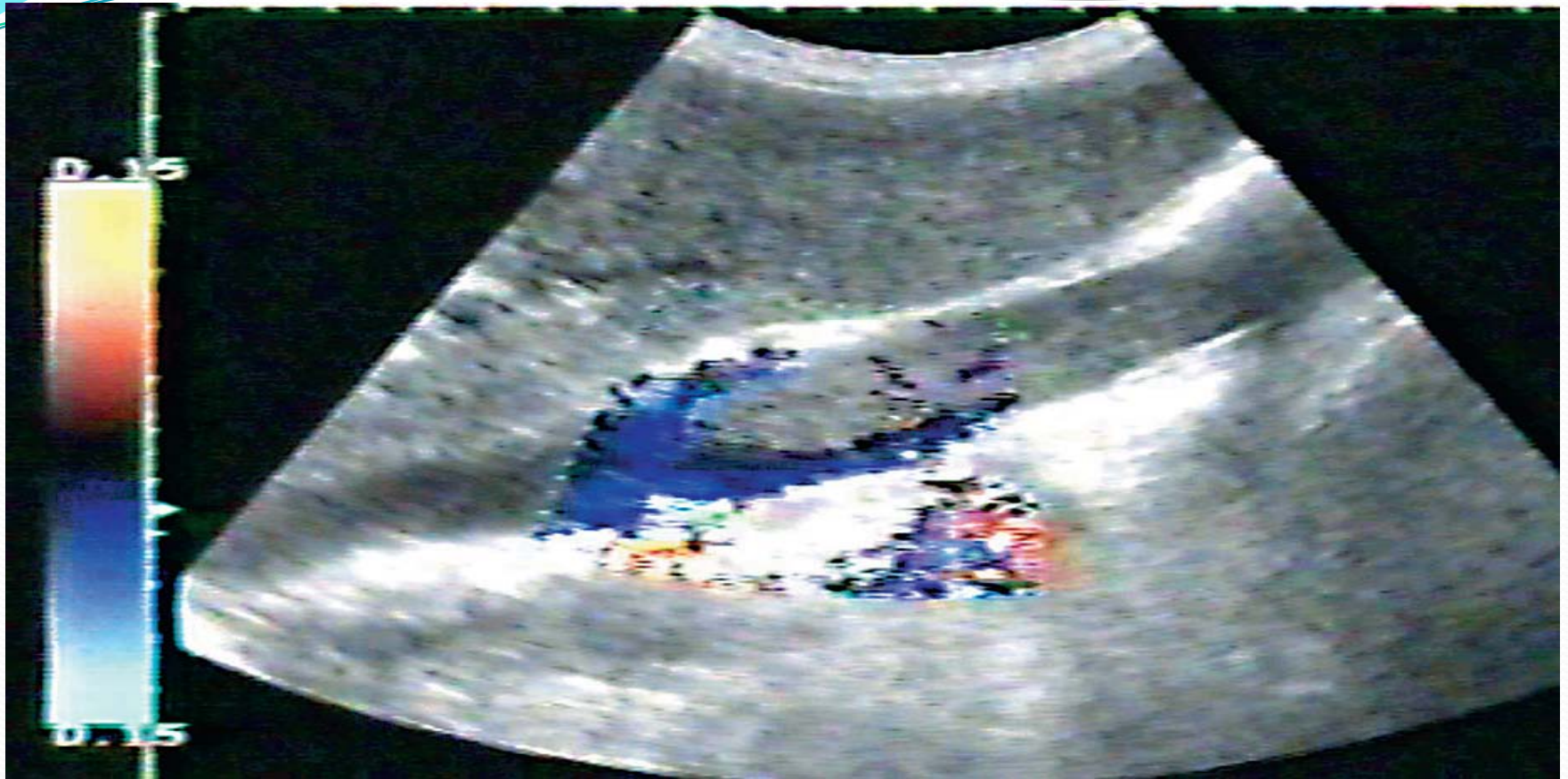

- Sematski prikaz tromba u lumenu VCI

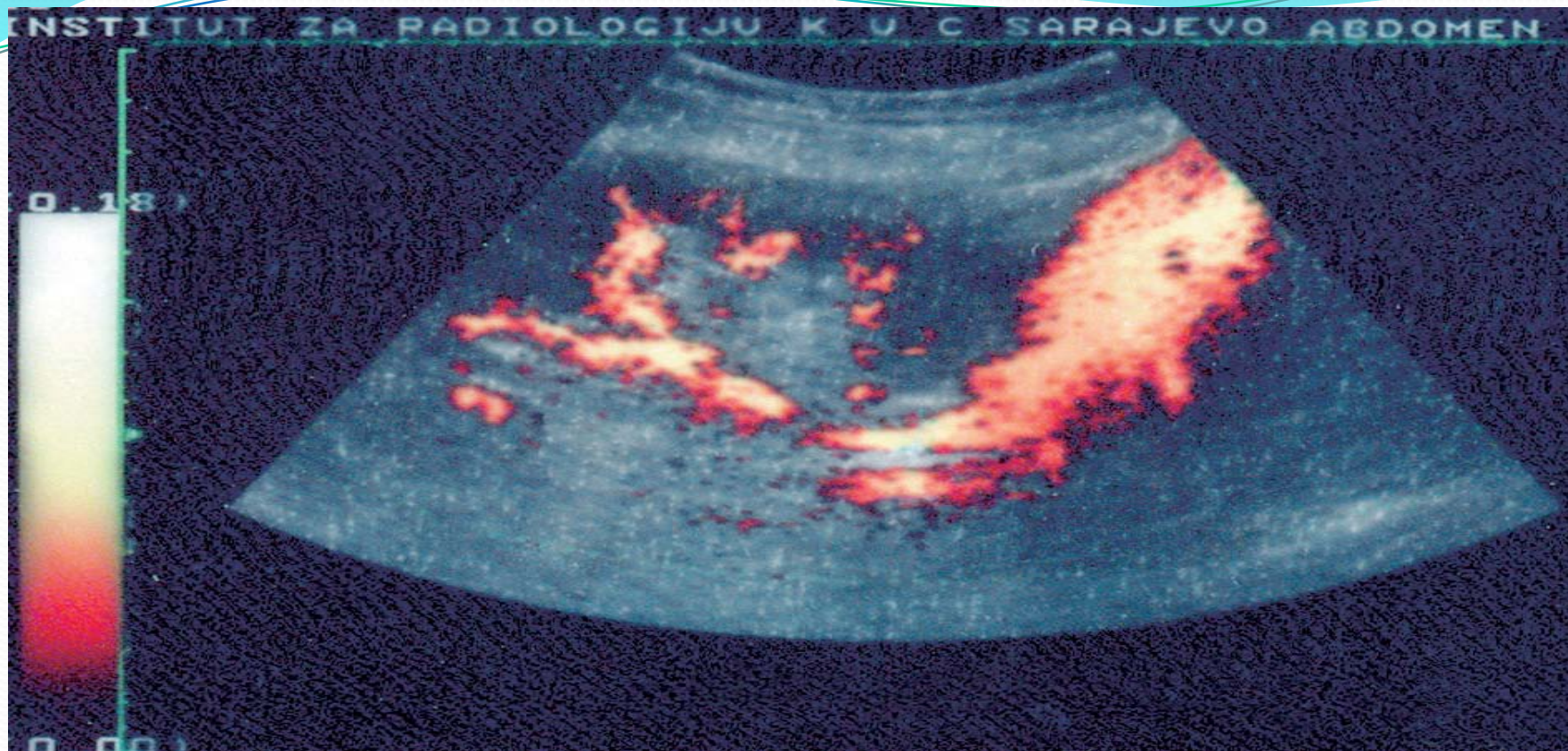

- Sematski prikaz renalne arterija kaj transplatiran bubreg



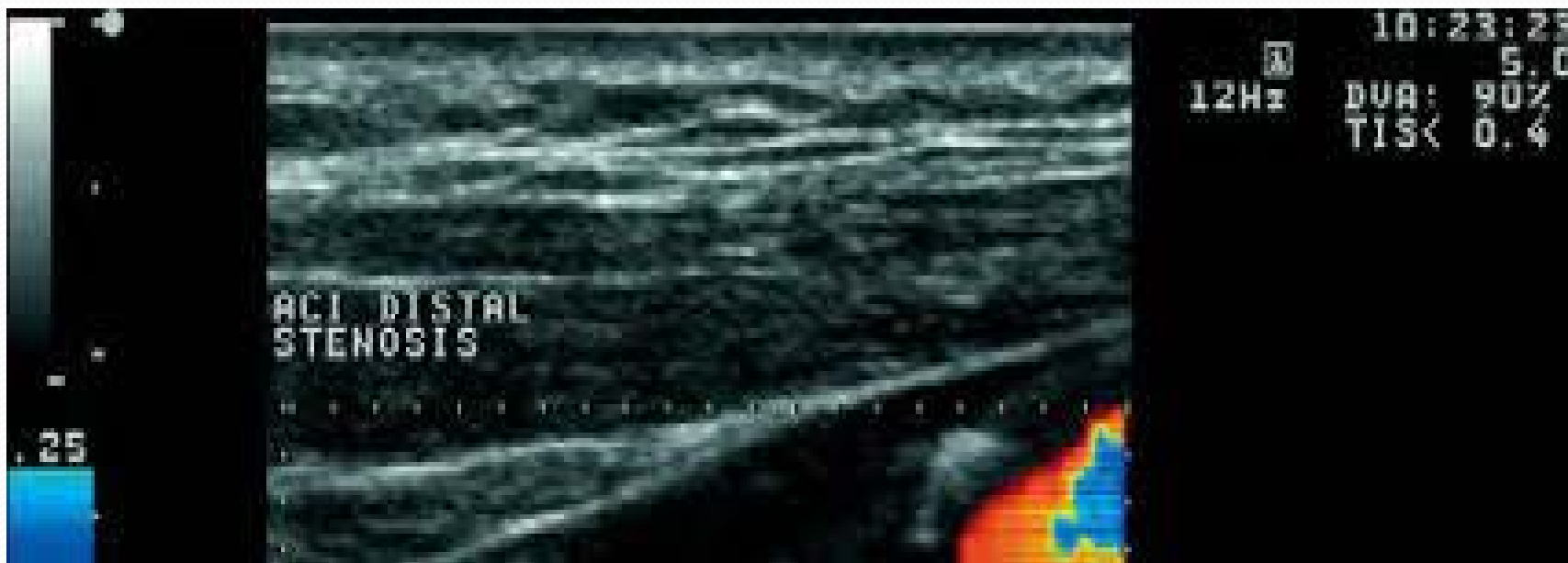

- Sematski prikaz distalna stenoze ACI







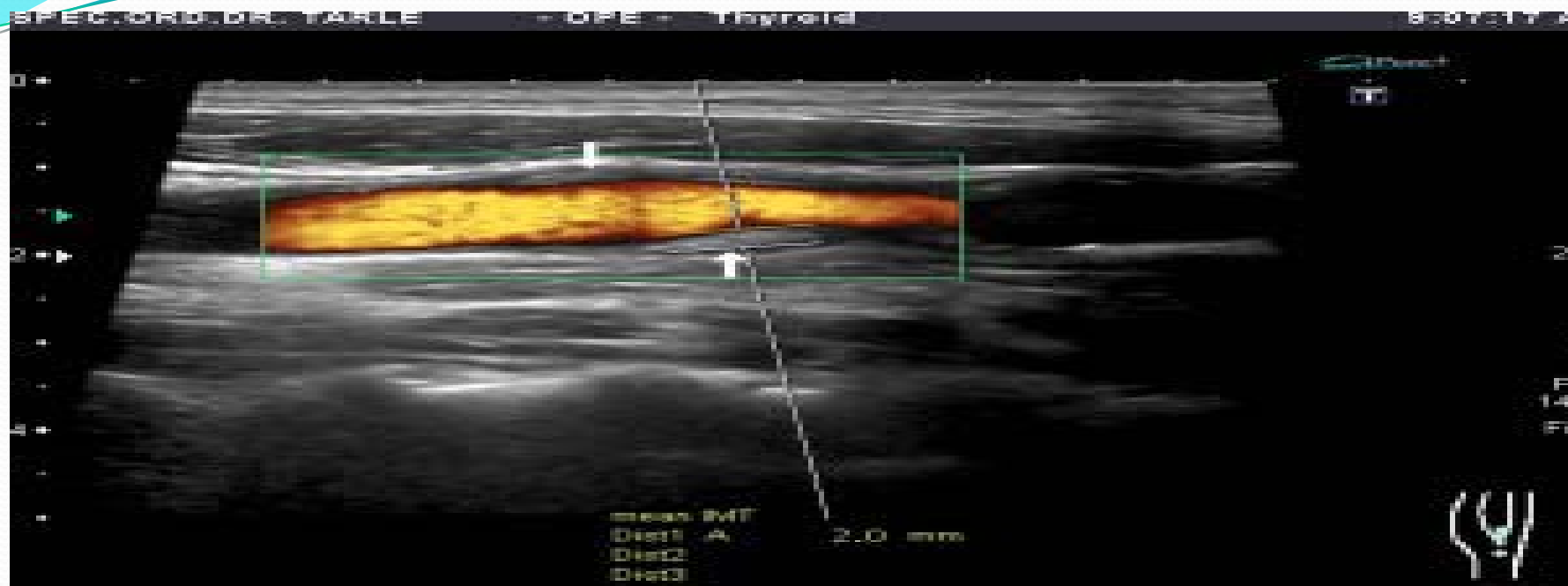

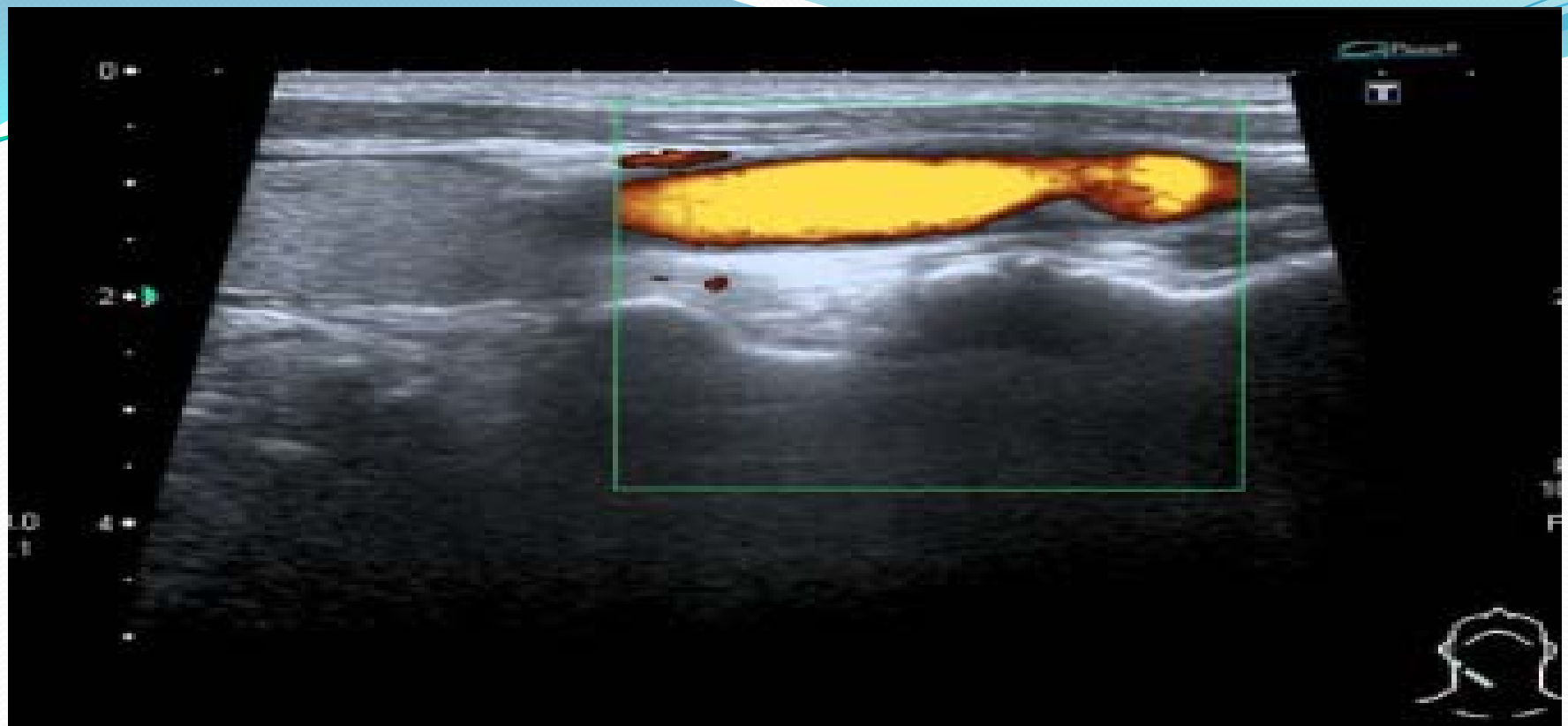

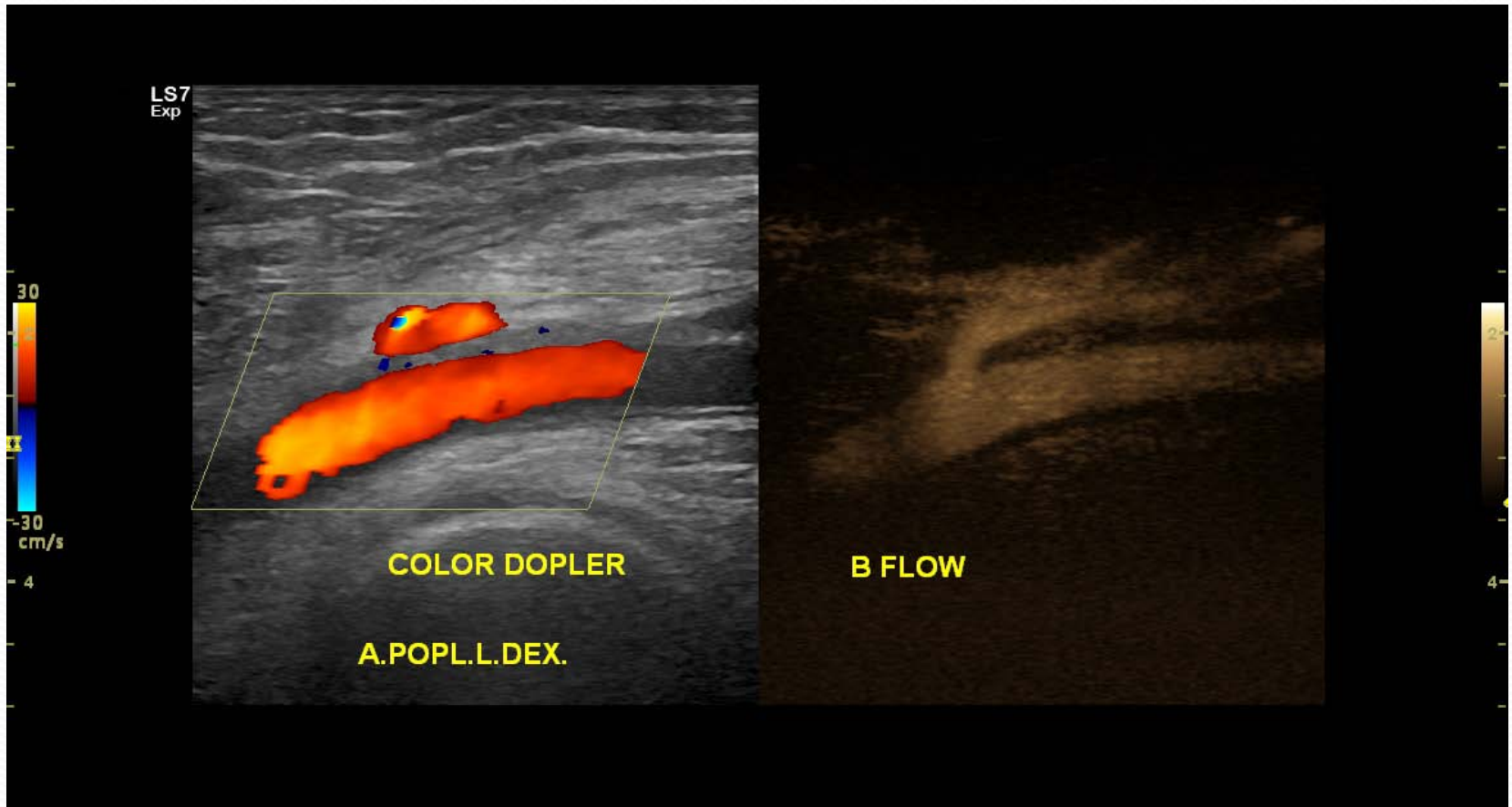

Za vreme na nasiot prestop na K.C. Vojvodina – Novi Sad gi obrabotivme
gorenavedenite sllajdovi.

Istite se prezentirani pred koleгите vo klinicka bolnica – Interno
oddelenie – Tetovo na den 15.07.2014 .

Vi blagodarime za vasata poddrska (Ministerstvo za zdravstvo) sto ni
ovozmozivte na ova strucna edukacija koja ke ni bide vo korist I na
nasite dragoceni pacienti.

So pocit:

dr. spec. Nadir Ajruli
Internist
Klinicka bolnica - Tetovo